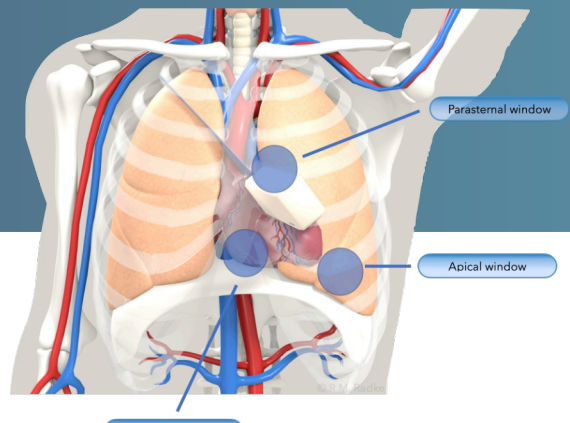
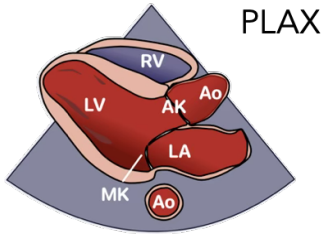
POCUS of the HEART



Parasternal views

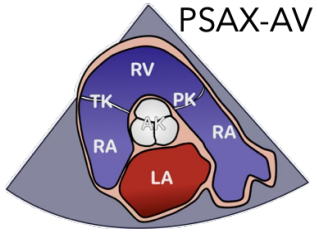
indicator to right shoulder

PLAX

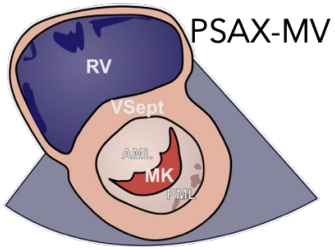


indicator to left shoulder

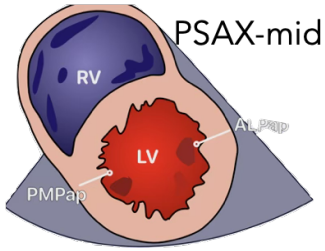
PSAX-AV



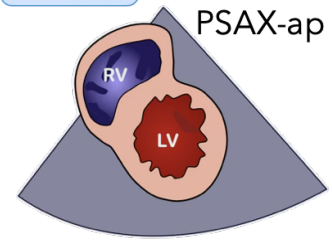
PSAX-MV



PSAX-mid



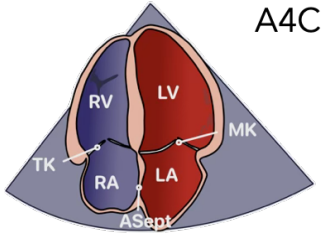
PSAX-ap



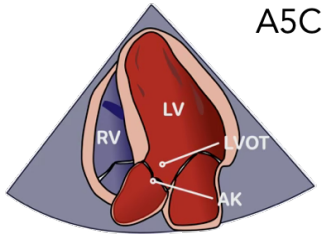
Apical views

indicator to left shoulder

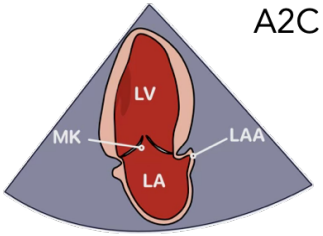
A4C



A5C

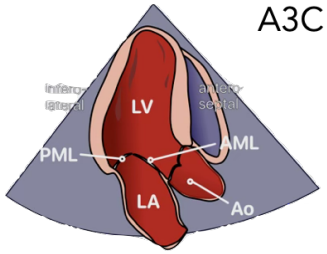


A2C



indicator to right shoulder

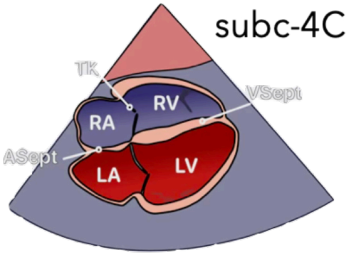
A3C



Subcostal views

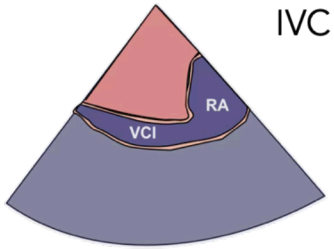
indicator to left shoulder

subc-4C



indicator to head

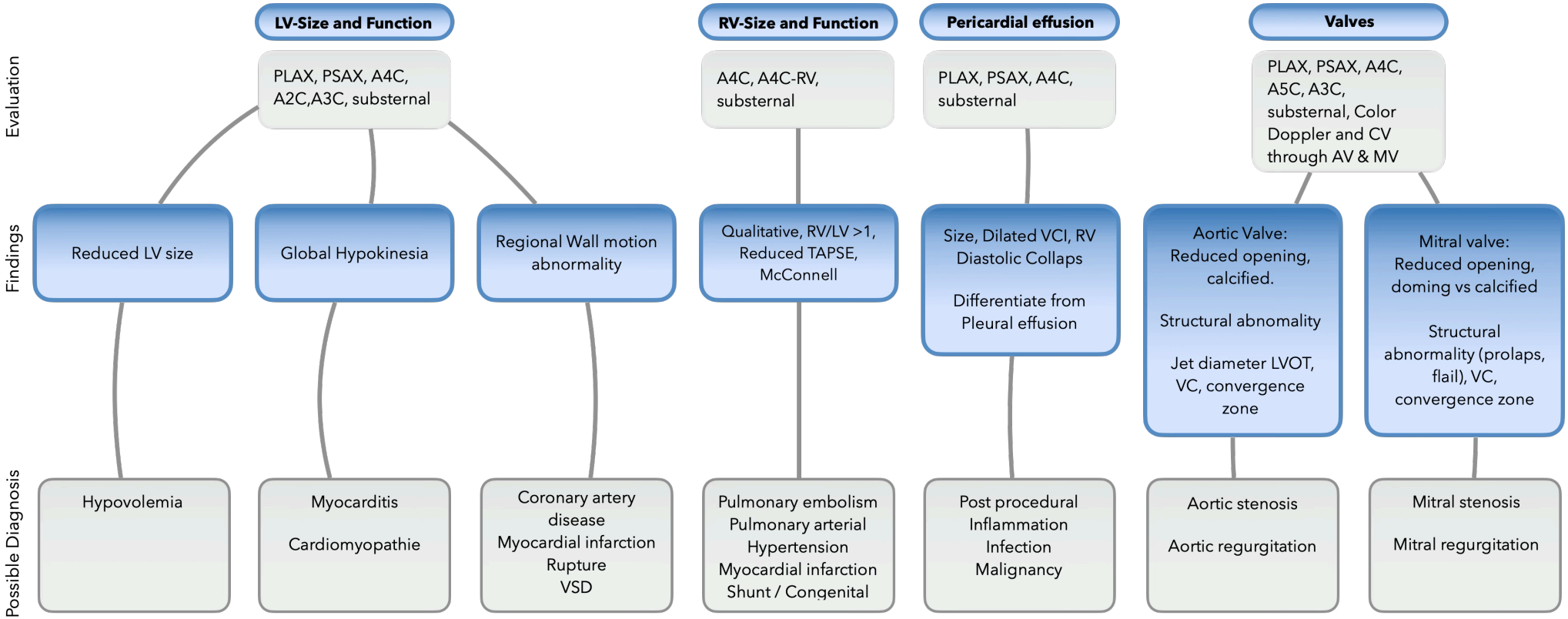
IVC



© 2026 R.M. Radke . radkeorwat.com/echokurse

radke orwat
CARDIOVASCULAR IMAGING

Evaluation and Diagnosis



Modified from Kovell et al. AJC, 2018

© 2026 R.M. Radke . radkeorwat.com/echokurse

radke orwat
CARDIOVASCULAR IMAGING